

3(2): 13-20, 2020; Article no.AJRS.55943

Hodgkin's Lymphoma Extra-nodal Presentation as Chest Wall Abscess Involving Sternum

Huma Akhtar^{1*}, M. Jamal Uddin¹ and M. Tahir¹

¹Department of Surgery, Abbasi Shaheed Hospital, Karachi, Pakistan.

Authors' contributions

This work was carried out in collaboration among all authors. Author HA designed the study, performed the statistical analysis, wrote the protocol, managed the literature searches and wrote the first draft of the manuscript. Authors MJ and MT managed the analyses of the study. All authors read and approved the final manuscript.

Article Information

Editor(s): (1) Dr. Robert Meves, São Paulo University, Brazil. (2) Dr. Franco Ferrante, University of Genoa, Italy. (3) Dr. Wagih Mommtaz Ghannam, Mansoura University, Egypt. Reviewers: (1) Deepak Sethi, Rabindra Nath Tagore Medical College, India. (2) Nicola Basso, Sapienza University of Rome, Italy. (3) Amal Halim, Mansoura University, Egypt. (3) Amal Halim, Mansoura University, Egypt.

Case Study

Received 18 February 2020 Accepted 25 April 2020 Published 02 May 2020

ABSTRACT

Hodgkin's lymphoma (HL) is a type of lymphoma which originates from lymphocytes. Most often, painless swollen lymph nodes may occur in the neck, under the arm, or in the groin. Symptoms can include pyrexia, night sweats and weight loss. Those affected may experience tiredness or itchiness. The osseous involution is unorthodox at the time of diagnosis. A case is described of Hodgkin's lymphoma extra-nodal involution presenting as an abscess in the chest wall involving sternum. A 22-year-old male presented with a painless swelling at anterior central chest wall. The clinical, radiological and histological characteristics of the disease can resemble other medical conditions, including Tuberculosis, making it difficult to diagnose as it is a very infrequent disease which often leads to delay in treatment.

Keywords: Hodgkin's lymphoma; extra-nodal involvement; chest wall abscess; tuberculosis.

*Corresponding author: E-mail: huma1345@hotmail.com;

1. INTRODUCTION

Hodgkin Lymphoma (HL) is a category of malignant neoplasms characterized morphologically by the presence of neoplastic giant cells the Reed – Sternberg (RS) cells admixed with a variable inflammatory infiltrate. RS cells express CD30 in addition to CD15 antigens [1].

The HL classification comprises, a) Classical Hodakin's lvmphoma. which includes Nodular Sclerosis (NS), Lymphocyte Depletion, Lymphocyte Rich and Mixed Cellularity (MC) HL and b) Lymphocyte Predominance as a separate entity [2]. It has two peaks of the bimodal distribution. First peak in the third decade and second in age 50 or older [3]. There is a common presentation of progressive painless lymphadenopathy, particularly of the cervical, supraclavicular, mediastinal in addition to the inguinal areas [4]. Extra-nodal HL accounts for <1% of HL cases with osseous involvement in advanced stages 9-35% [5].

Usual sites of HL bone lesions include the vertebrae and the ribs, while currently there is an even rarer sternal involvement, with only nine cases reported. A study in Pakistan, involving 658 patients showed that HL has a bimodal distribution with a 5:1 ratio between male and female, and that the MC subtype is more common. Throughout the developing countries, the NS subtype was more prevalent; however, the distribution of bimodal age conforms to ours [6].

2. CASE REPORT

A 22-year-old male with a pruritic rash on his chest five months prior to presentation associated with two swellings in the right axilla for one month. The rash and the axillary swellings increased gradually in size, with intermittent purulent discharge. Accompanied with undocumented low-grade fever for a month and weight loss of nearly 6-7 kilograms since the eruption of the rash. There was a positive history of tuberculosis contact in early years.

On examination, the patient weighed 46 kilograms and was alert, awake and fully oriented. There were two ulcerating wounds over the sternal body measuring approximately 7 by 2.5 cm and 5 by 1.5 cm, respectively. The ulcers were irregular in shape and margins, with no discharge. Two non-tender axillary swellings measuring 2 cm each, firm in consistency with irregular margins and immobile (Fig. 1). There

Akhtar et al.; AJRS, 3(2): 13-20, 2020; Article no.AJRS.55943

was cervical, axillary and inguinal lymphadenopathy, bilaterally and clinically anemia was present.

Investigation revealed an elevated erythrocyte sedimentation rate (ESR) of 110 mm/h and total leucocyte count (TLC) of 21.1×10^9/I, baseline hematological investigations were otherwise under normal limits. A sputum culture and sensitivity, together with gene X-pert were negative for M. tuberculosis. Viral screening for Hepatitis B, C and HIV were negative as well.

Incision and drainage were performed, the cavity was cleared of slough and necrotic tissue without any bony particles (Fig. 2). The cavity was kept exposed for secondary healing. The wall biopsy obtained from the procedure was inconclusive.

Chest CT scan with contrast showed; destruction of sternum, adjacent ribs with soft tissue thickening and the muscles of chest wall bilaterally. Increased density of retrosternal fat indicative of infiltration and inflammation with no collection was seen in mediastinum suggestive of soft tissue infection with osteomyelitis most likely tuberculosis (Fig. 3).

Debridement of the wound was performed again and a biopsy sample was sent of the wound along with an inguinal lymph node which revealed complete effacement of lymph node architecture by a lymphoid neoplasm arranged in nodules. The lymphoid population comprised of scattered large atypical cells against the polymorphous background of mixed inflammatory cells including lymphocytes, histiocytes and plasma cells. The cells show a moderate amount of eosinophilic cytoplasm and vesicular nuclei with prominent eosinophilic nucleoli. Few cells were bilobed and few had multilobed nuclei. Sections from anterior chest wall revealed fibrocartilaginous tissue exhibiting lymphoid infiltrate comprising of scattered large atypical cells against the population of mature lymphocytes. Immunohistochemical staining displayed:

LCA: Negative PAN B (CD20), PAN T (CD3): Negative CD30 (Ki-1): Positive CD15 (GAA): Positive PAX5: Weakly Positive

Based on morphological and immune histochemical features, a diagnosis of Classic HL; Nodular Sclerosis type was made.



Fig. 1. Showing anterior chest wall abscesses

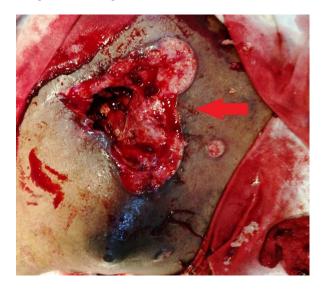

Fig. 2. Anterior chest wall wound per-operatively which was debrided containing slough and have a hollow space

The oncological department was taken onboard. Directed hematological investigations showed high LDH levels of 369 IU/L. A chest CT scan exhibited complete destruction of the body of sternum and partial destruction of manubrium sterni, associated with adjacent soft tissue thickening and mild residual collection, bulging into the left hemithorax and mediastinum. Post intervention changes with soft tissue defect were seen anterior to the body of sternum. There was destruction of medial end of right 3rd and 2nd left rib. Multiple enlarged lymph nodes were seen in pre-vascular region. Mild left sided pleural

effusion was observed. Multiple enlarged bilateral axillary lymph nodes were seen. Multiple sub-cutaneous deposits seen in upper anterior abdominal wall on right side anterior to liver. Multiple enlarged nodal masses seen along bilateral external iliac vessels. Bilateral enlarged multiple inguinal lymph nodes seen. Hepatosplenomegaly noted. There was no evidence of ascites. Rest of viscera were normal. PET-CT scan showed hypermetabolic lymphadenopathy both above and below the diaphragm with large lymphomatous mass in the anterior chest wall destructing sternum and

costochondral junctions. Left sided moderate pleural effusion with hypermetabolic pleural deposits. Few hypermetabolic deposits in the peritoneum representing peritoneal deposits. Evidence of mild hepatosplenomegaly. Multiple hypermetabolic soft tissue deposits are seen in the subcutaneous tissues of the chest, abdomen and pelvic regions. Homogenously increased metabolic activity in the skeleton without any discrete focal uptake, likely due to marrow hyperplasia. According to the modified Ann Arbor staging findings suggestive of stage IV disease.

The multidisciplinary team, opted for chemotherapy. Followed by 4 cycles of ABVD chemotherapy follow-up PET CT showed significant interval regression of cervical, supraclavicular, mediastinal. axillary, retroperitoneal and inguinal lymphadenopathy along with interval resolution of left sided pleural effusion as well as hypermetabolic pleural deposits complete resolution with of hypermetabolic peritoneal deposits with hepatosplenomegaly. Significant improvement of anterior chest wall lesion. As compared to the previous PET CT there is significant improvement suggesting excellent response to chemotherapy. However, solitary hypermetabolic node is seen in the aortopulmonary region showing SUVmax 7.2. According to Deauville 5PS findings represent partial metabolic response.

3. DISCUSSION

Hodgkin lymphoma is an unusual malignancy of B-cell origin mainly involving the lymph nodes and the lymphatic system. Higher incidence rates have been shown in the developed countries, with males affected more than females and lower in Asia. Globally, 15% accounts for Hodgkin's lymphoma amongst all cancers in young adults affecting quality of life [7]. HL accounts for 10– 15% of all lymphomas. Extra-nodal lymphomas

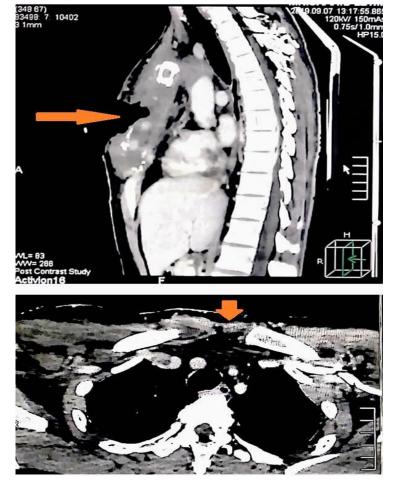

Fig. 3. Chest CT scan sagittal and axial views showing anterior chest wall defect in both views

account for 2-16% of all HL [8]. An extra-nodal presentation is an uncommon representation of HL and the most common sites of presentation for extra-nodal osseous extension mostly located in the vertebrae and ribs, while an extra-nodal presentation in the sternum is rarer [9]. Primary lymphoma bone secondary of or to hematogenous, direct contiguous spread from the lymph nodes or soft-tissue mass are the possible ways of osseous involvement [10]. Primary osseous HL is the diagnosis labelled to the patients who have osseous involvement with no associated extra osseous sites. Involvement of more than one osseous site termed as primary multifocal osseous HL [11]. Ann Arbor staging is being used for the selection of treatment based on accurate clinical stage showed in Fig. 4.

Osseous involvement perplexes the disease progression and denotes widespread disease which is labelled as stage IV [5]. Literature review has been done from Pubmed using key words Hodgkin's lymphoma, sternal Invovement and osseous from year 1966-2020 includes 21

Akhtar et al.; AJRS, 3(2): 13-20, 2020; Article no.AJRS.55943

cases in total of HL involving sternum which is summarized in Table 1.

After literature review of the osseous involution of HL denotes that the majority of cases have been associated with local or distant lymph node involution. Osseous involvement of HI presenting as a sternal lesion is quite eccentric. Frequently involved bones were the sternum, vertebrae. femur and ribs. Through chemotherapy and radiation, most patients could accomplish absolute remission. Usually, the patients showed a good prognosis as the outcome of timely treatment.

It is worth noting that, whole-body PET-CT is gaining growing interest in the period of imaging. The benefit of PET-CT as opposed to other approaches is the early identification of the disease [30]. For initial staging, restaging and follow-up of patients with lymphoma PET-CT has been used widely [31]. In an earlier metaevaluation, when used to stage and restage patients with lymphoma PET-CT demonstrated

Stage I	Involvement of one lymph node or a group of adjacent nodes.
Stage	Involvement of two or more lymph node regions on the same side of the diaphragm (a thin
II	muscle below the lungs)
Stage III	Involvement of lymph node groups on both sides of the diaphragm (for example, neck, chest and abdomen)
Stage	Involvement of lymph nodes on both sides of the diaphragm and/or involvement of organs such
IV	as the lungs, spleen, liver, bones or bone marrow

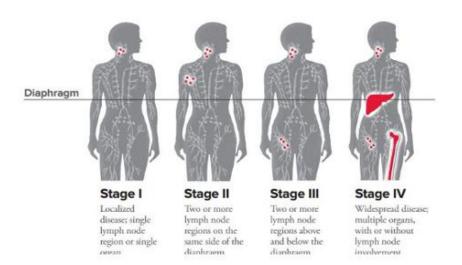

Fig. 4. Ann arbor staging for Hodgkin's lymphoma

#	Author and year	Age and sex	Sternum involved initially	Primary diagnosis	Туре	Stage	Extra-sternal involvement	Treatment
1.	Arnold et al. [12]	21; F	Yes	Chondro-sarcoma	N/A	N/A	Yes	Resection followed by RT
	· ·							
2.	Manoli et al. [13]	14; M	Yes	EG	N/A	N/A	Yes	RT
3.	Manoli et al. [13]	19; F	Yes	HL	NS	IIAE	Yes	RT
4.	Sullivan et al. [14]	22; F	Yes	HL	NS	N/A	Yes	RT
5.	Miano et al. [15]	9; M	Yes	HL	NS	IIIAE	Yes	RT+CT
6.	Borg et al. [16]	23; M	N/A	HL	NS	IIA	Yes	RT+CT
7.	Ostrowski et al. [17]	50; M	Yes	HL	N/A	N/A	Yes	RT
8.	Ostrowski et al. [17]	58; M	Yes	HL	N/A	N/A	Yes	RT
9.	Ostrowski et al. [17]	20; M	No	HL	N/A	N/A	Yes	RT
10.	Petkov et al. [18]	33; M	No	HL	NS	IIB	Yes	CT followed by auto-SCT
11.	Priola et al. [19]	20; M	Yes	EG, IHC revealed HL	NS	N/A	Yes	RT+CT
12.	Daizyrena et al. [20]	18; M	Yes	HL	N/A	N/A	Yes	СТ
13.	Karimi et al. [21]	82; F	Yes	HL	N/A	N/A	Yes	No treatment
14.	Langley et al. [22]	7; M	Yes	ТВ	N/A	IV	Yes	СТ
15.	Biswas et al. [23]	21; M	Yes	ТВ	NS	IVB	Yes	CT followed by RT
16.	Oshikawa et al. [24]	28; M	Yes	HL	MC	IV	Yes	CT followed by RT
17.	Goyal et al. [25]	25, F	Yes	LCH	NS	IIIB	Yes	Initially RT followed by CT
18.	Singh et al.[26]	30; F	Yes	ТВ	MC	N/A	Yes	СТ
19.	Jain et al. [27]	30; F	Yes	HL	NS	IEB	N/A	CT+RT
20.	Li et al. [28]	25; F	Yes	HL	NS	N/A	Yes	СТ
21.	Yi-Yu et al. [29]	47; F	Yes	MM	MC	N/A	Yes	СТ

Table 1. Showing details of all the cases of Hodgkin's lypmhoma involving sternum reported from 1966-2020

Abbreviations: F: Female, M: Male, EG: Eosinophilic Granuloma, HL: Hodgkin's Lymphoma, IHC: Immuno-histochemistry, TB: Tuberculosis, LCH: Langerhans Cell Histiocytosis, MM: Mediastinal Mass, NS: Nodular Sclerosis, MC: Mixed Cellularity, CT: Chemotherapy,

RT: Radiotherapy, SCT: Stem Cell Transplantation.

high positivity and specificity [32]. PET-CT is commonly for response assessment during and after therapy [33]. Early intermediate PET-CT scans have also been shown to be a sensitive prognostic predictor in patients with advanced stage and extra-nodal disease after 2–4 cycles of standard-dose chemotherapy [34]. In this study, HL's sternal infiltration was diagnosed as nodular sclerosing type stage IV disease; the most benign and shows promising prognosis. Chemotherapy was the preferred approach based on all of the pacing and imaging techniques.

4. CONCLUSION

In conclusion, the case presented was stage IV and responded well to 4 cycles of ABVD chemotherapy which resulted in disease regression along with complete wound healing. For current polychemotherapy, the long-term prognosis is promising for affected patients.

CONSENT

Informed consent was obtained from the patient to publish the data concerning this case.

ETHICAL APPROVAL

As per international standard or university standard written ethical approval has been collected and preserved by the authors.

COMPETING INTERESTS

Authors have declared that no competing interests exist.

REFERENCES

- Pileri S, Ascani S, Leoncini L, Sabattini E, Zinzani P, Piccaluga P, et al. Hodgkin's lymphoma: The pathologist's viewpoint. Journal of Clinical Pathology. 2002;55(3): 162-176.
- Hansmann ML, Willenbrock K. WHO classification of Hodgkin's lymphoma and its molecular pathological relevance. Pathologe. 2002;23(3):207-18.
- Thomas RK, Re D, Zander T, Wolf J, Diehl V. Epidemiology and etiology of Hodgkin's lymphoma. Ann Oncol. 2002;13(Suppl 4): 147-52.
- 4. Men Y, Sun X, Wei D, Yu Z. Primary extranodal head and neck classical

Hodgkin lymphoma: A rare clinical case report. Experimental and Therapeutic Medicine. 2016;12(2):1007–1011.

- Li Y, Qin Y, Zheng L, Liu H. Extranodal presentation of Hodgkin's lymphoma of the sternum: A case report and review of the literature. Oncology Letters. 2018;15(2): 2079–2084.
- Siddiqui N, Ayub B, Badar F, Zaidi AHodgkin's lymphoma in Pakistan: A clinico-epidemiological study of 658 cases at a cancer center in Lahore. Asian Pac J Cancer Prev. 7:651-655.
- Salati M, Cesaretti M, Macchia M, Mistiri ME, Federico M. Epidemiological overview of Hodgkin lymphoma across the Mediterranean basin. Mediterranean Journal of Hematology and Infectious Diseases. 2014;6(1):e2014048.
- 8. Gaudio F, Pedote P, NiccoliAsabella A, Ingravallo G, Sindaco P, Alberotanza V, Perrone T, Laddaga FE, Rubini G, Stabile Ianora AA, Specchia G. bone involvement in Hodgkin's lymphoma: Clinical features and outcome. Acta Haematol. 2018;140: 178-182.
- 9. Biswas A, Puri T, Goyal S, et al. Osseous Hodgkin's lymphoma-review of literature and report of an unusual case presenting as a large ulcerofungating sternal mass. Bone. 2008;43(3):636–640.
- Israel O, Mekel M, Bar-Shalom R, et al. Bone lymphoma: 67Ga scintigraphy and CT for prediction of outcome after treatment. J Nucl Med. 2002;43(10):1295– 1303.
- Langley CR, Garrett SJ, Urand J, Kohler J, Clarke NM. Primary multifocal osseous Hodgkin's lymphoma. World J Surg Oncol. 2008;6:34. [Published 2008 Mar 17]

 Arnold HS, Meese EH, D'Amato NA, Maughon JS. Localised Hodgkin's disease presenting as a sternal tumor and treated by total sternectomy. Ann Thorac Surg. 1966;2:87–93.

- Manoli A, Blaustein JC, Pedersen HE. Sternal Hodgkin's disease: Report of two cases. Clin Orthop Relat Res. 1988;228: 20–25.
- 14. Sullivan WT, Solonick DM. Case report 414: Nodular sclerosing Hodgkin disease involving sternum and chest wall. Skeletal Radiol. 1987;16(2):166–169.
- 15. Miano C, Lombardi A, Russo LA, Ceci A, Baronci C, Bonaldi U, et al. Hodgkin's lymphoma with nodular sclerosis. A report

of a case with an unusual sternal location at the onset. Paediatr Med Chir. 1991;13: 639–40.

- Borg MF, Chowdhury AD, Bhoopal S, Benjamin CS. Bone involvement in Hodgkin's disease. Australas Radiol. 1993; 37:63–66.
- Ostrowski ML, Inwards CY, Strickler JG, Witzig TE, Wenger DE, Unni KK. Osseous Hodgkin disease. Cancer. 1999;85(5): 1166–1178.
- Petkov R, Nossikoff AV, Alexandrova K, Stanchev A, Ousheva R, Hadgiev E. A case of sternal involvement in an early relapse of hodgkin disease verified with ultrasound guided core needle biopsy. Eur J Radiol Extra. 2006;60(2):75–78.
- Priola SM, Priola AM, Cataldi A, Fava C. Nodular sclerosing Hodgkin disease presenting as a sternal mass. Br J Haematol. 2006;135(5):594.
- Daizyreena WJW, Mar@Salmah JW, Abdul K. Hodgkin lymphoma of sternum: a rare occurrence. Malaysian J Med Sci. 2006;(Supp 13):120.
- 21. Karimi S, Mohammadi F, Pejhan S, Zahirifard S, Azari PA. An unusual presentation of Hodgkin's lymphoma as a chest wall abscess in association with old tuberculosis. Tanaffos. 2007;6:71–74.
- 22. Langley CR, Garrett SJ, Urand J, Kohler J, Clarke NM. Primary multifocal osseous Hodgkin's lymphoma. World J Surg Oncol. 2008;6:34.
- 23. Biswas A, Puri T, Goyal S, et al. Osseous Hodgkin's lymphoma-review of literature and report of an unusual case presenting as a large ulcerofungating sternal mass. Bone. 2008;43(3):636–640.
- Oshikawa G, Arai A, Sasaki K, Ichinohasama R, Miura O. Primary multifocal osseous Hodgkin lymphoma. RinshoKetsueki. 2009;50:92–96.
- 25. Goyal S, Biswas A, Puri T, Gupta R, Julka PK. Osseous Hodgkin's lymphoma with sternal involvement at presentation:

Diagnostic challenges. Clin Cancer Investig J. 2015;4:447–50.

- Singh S, Jenaw RK, Jindal A, Bhandari C. Hodgkin's lymphoma presenting as lytic sternal swelling. Lung India. 2015;32(4): 410–412.
- 27. Jain A, Gupta N. Primary Hodgkin's lymphoma of the sternum: Report of a case and review of the literature. Journal of clinical and diagnostic research: JCDR. 2016;10(6):XE07–XE10.
- Li Y, Qin Y, Zheng L, Liu H. Extranodal presentation of Hodgkin's lymphoma of the sternum: A case report and review of the literature. Oncology Letters. 2018;15(2): 2079–2084.
- 29. Yin YY, Zhao N, Yang B, Xin H. Sternal Hodgkin's lymphoma: A case report and review of literature. World Journal of Clinical Cases. 2020;8(3):638–644.
- Moog F, Kotzerke J, Reske SN. FDG PET can replace bone scintigraphy in primary staging of malignant lymphoma. J Nucl Med. 1999;40(9):1407–141.
- 31. Seam P, Juweid ME, Cheson BD. The role of FDG-PET scans in patients with lymphoma. Blood. 2007;110:3507– 3516.
- Isasi CR, Lu P, Blaufox MD. A metaanalysis of 18F-2-deoxy-2-fluoro-Dglucose positron emission tomography in the staging and restaging of patients with lymphoma. Cancer. 2005;104(5):1066– 1074.
- Juweid ME. Utility of positron emission tomography (PET) scanning in managing patients with Hodgkin lymphoma. Hematology Am Soc Hematol Educ Program. 2006;259–511.
- 34. Gallamini A, Rigacci L, Merli F, et al. The predictive value of positron emission tomography scanning performed after two courses of standard therapy on treatment outcome in advanced stage Hodgkin's disease. Haematologica. 2006;91(4):475– 481.

© 2020 Akhtar et al.; This is an Open Access article distributed under the terms of the Creative Commons Attribution License (http://creativecommons.org/licenses/by/4.0), which permits unrestricted use, distribution, and reproduction in any medium, provided the original work is properly cited.

Peer-review history: The peer review history for this paper can be accessed here: http://www.sdiarticle4.com/review-history/55943